



**PATIENT PRESENTING CLINICAL SIGNS**

**PATIENT** Babs Jacquette History: Acute onset lethargy and hyporexia. Normal feces.

**SPECIES** Physical Examination: N/A.

Feline Urinalysis: N/A.

CBC: N/A.

**BREED** Serum Biochemistry: N/A.

DSH Radiographic Findings: N/A.

**SEX**

FS

**AGE**

11 years

**WEIGHT**

17.4 #

**INTERPRETED BY**

Remo Lobetti, BVSc,  
MMedVet (Med), PhD,  
Dipl. ECVIM

**ULTRASONOGRAPHIC EXAMINATION OF THE ABDOMEN**

**Urinary System**

Full urinary bladder with normal thickness and echogenic appearance of the wall. Small amount of floating hyperechogenic sediment. No uroliths evident.

Normal trigone area, proximal urethra, and iliac blood vessels.

Normal iliac lymph nodes. Ureters not visualized.

Normal renal size, echogenic appearance, cortico-medullary differentiation, pelvis, and capsule.

**Reproductive System**

N/A.

**Adrenal Glands**

Normal shape, echogenic appearance, size, and position. Right 1.33 x 0.63 cm.

**Spleen**

Normal size and echogenic appearance. Smooth homogenous parenchyma, regular capsule, and normal vasculature. Large isoechogenic mass on the tail of the spleen with resultant bulging of the overlying capsule.

**Liver**

Normal size with a diffuse mottled echogenic and coarse appearance, and prominent portal markings. No nodules or masses evident. Full gall bladder containing normal anechoic bile. Normal thickness and appearance of the gall bladder wall. Normal bile duct.

**Gastrointestinal**

Normal appearance of the stomach, duodenum, small intestine, ileo-cecal junction, and colon with no loss of layering, normal wall thickness and peristaltic activity, and no distension of the lumen.

**IMAGING PERFORMED BY**

Dr Paul Kim

**HOSPITAL NAME**

Ridgefield Park Animal  
Hospital

**REFERRING VET**

Dr Paul Kim

**INVOICE**

303016

**DATE**

6/7/22



**PATIENT** *Pancreas*

Babs Jacquette Normal size (0.5 cm) and echogenic appearance. Regular capsule. Normal echogenic appearance of the mesentery and fat surrounding the pancreas.

**SPECIES** *Free Abdomen*

Feline No mesenteric lymphadenomegaly.  
No ascites.

**BREED** **ULTRASONOGRAPHIC FINDINGS**

DSH Primary Findings:

- SEX**
- Hepatopathy.
  - Splenic mass.

FS

**AGE** Secondary Findings:

- 11 years
- Urinary bladder sediment.

**WEIGHT** **INTERPRETATION OF THE FINDINGS & FURTHER RECOMMENDATIONS**

17.4 # Etiologies for the hepatopathy would be reactive, cholangio-hepatitis complex, lipidosis, granulomatous disease, and infiltrative neoplasia.

**INTERPRETED BY** Etiologies for the splenic mass would be hyperplasia, granuloma, hematoma, and neoplasia.

Remo Lobetti, BVSc, MMedVet (Med), PhD, Dipl. ECVIM Further assessment would be urine analysis, CBC, serum biochemistry, and FNA cytology of the liver and splenic mass.

**IMAGING PERFORMED BY** Specific therapy would be dependent on an etiological diagnosis.

Dr Paul Kim

**HOSPITAL NAME**

Ridgefield Park Animal Hospital

**REFERRING VET**

Dr Paul Kim

**INVOICE**

303016

**DATE**

6/7/22



**PATIENT IMAGES**

Babs Jacquette

**Liver**

**SPECIES**

Feline

**BREED**

DSH

**SEX**

FS

**AGE**

11 years

**WEIGHT**

17.4 #



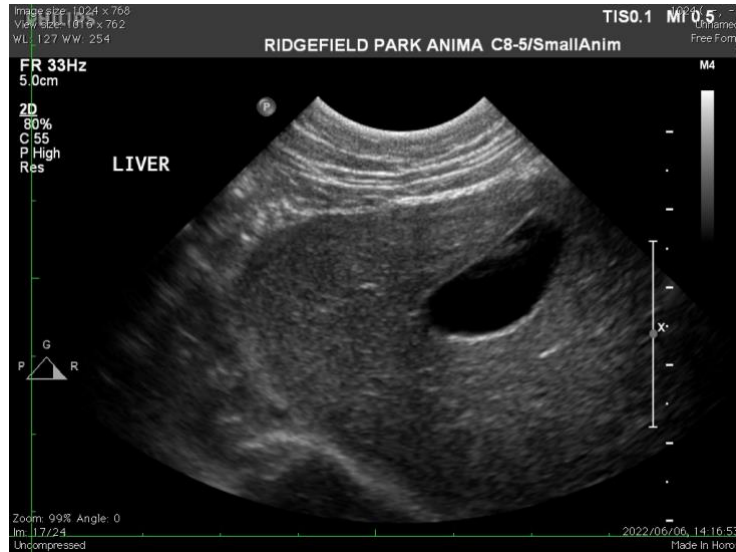

**Spleen**



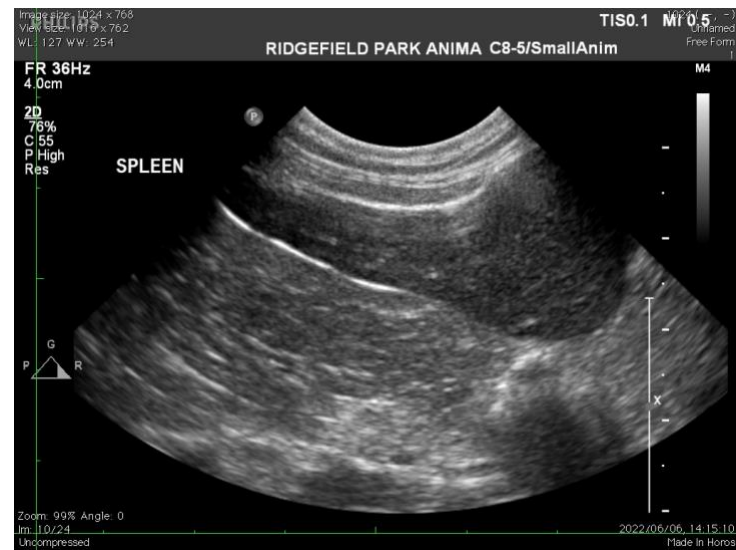

**INTERPRETED BY**

Remo Lobetti, BVSc,  
MMedVet (Med), PhD,  
Dipl. ECVIM

**IMAGING PERFORMED BY**

Dr Paul Kim

**HOSPITAL NAME**

Ridgefield Park Animal  
Hospital

**REFERRING VET**

Dr Paul Kim

**INVOICE**

303016

**DATE**

6/7/22

The information and recommendations provided are based on the images presented by the referring veterinarian. No evaluation can be communicated regarding pathology that was not visible in the image/video clips provided.

Thank you for this referral. If the clinical or image interpretation does not parallel your findings or if I can be of any further assistance, please contact me.

**Remo Lobetti**, BVSc, MMedVet (Med), PhD, Dipl. ECVIM (Internal Medicine)  
[rlobetti@mweb.co.za](mailto:rlobetti@mweb.co.za)